PARTHENON
PUBLISHING

Edited by Asim Kurjak and Sanja Kupesic

CLINICAL APPLICATION OF 3D SONOGRAPHY



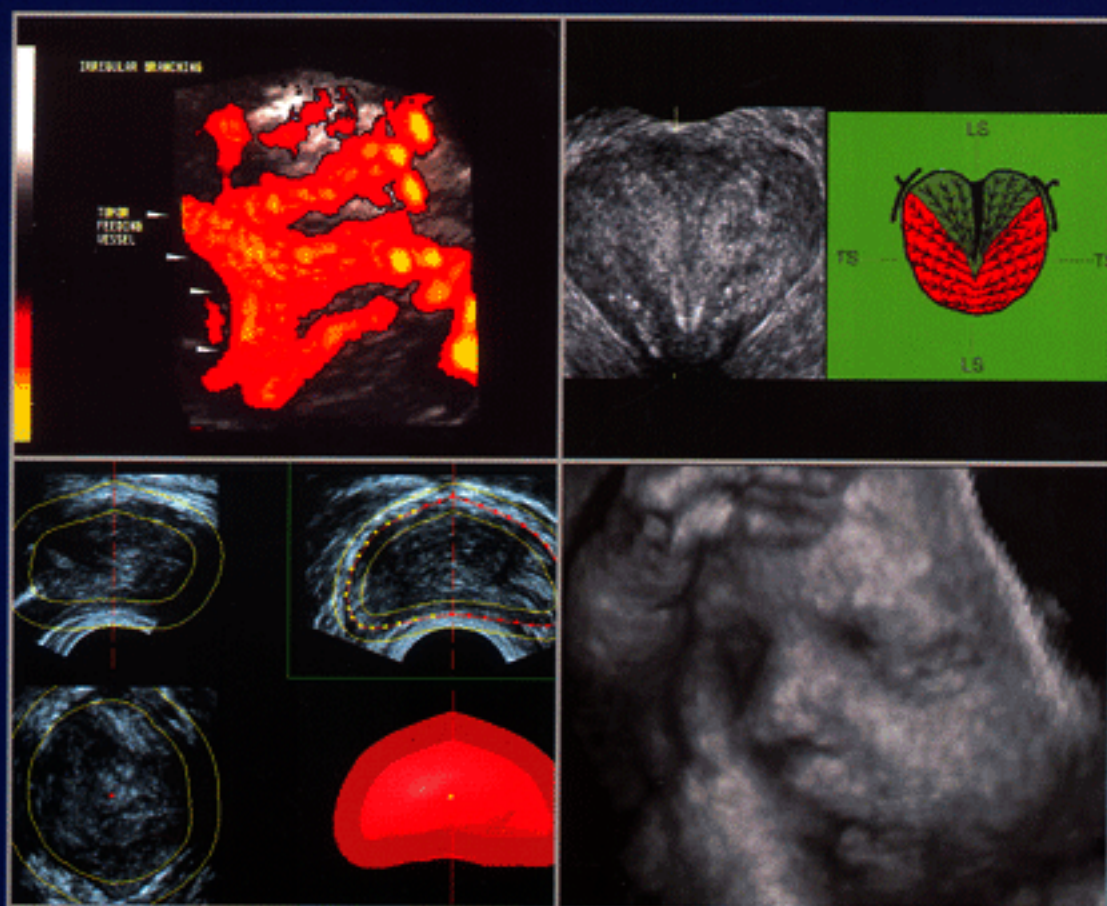

Contents

List of principal contributors	vii
Foreword	ix
1. Methodology of three-dimensional ultrasound <i>F. Wiesauer</i>	1
2. Three-dimensional and power Doppler in the study of angiogenesis <i>A. Kurjak, S. Kupesic and T. Zodan</i>	7
3. Ovarian lesions assessed by three-dimensional and power Doppler ultrasound <i>A. Kurjak and S. Kupesic</i>	23
4. The use of echo contrast in the investigation of adnexal tumors <i>S. Kupesic and A. Kurjak</i>	35
5. Three-dimensional ultrasound and the Fallopian tube <i>A. Kurjak, S. Kupesic and T. Zodan</i>	43
6. The assessment of uterine lesions <i>S. Kupesic, A. Kurjak and D. Bjelos</i>	55
7. The assessment of female infertility <i>S. Kupesic and A. Kurjak</i>	67
8. Three-dimensional ultrasound and power Doppler for the diagnosis of septate uterus <i>S. Kupesic and A. Kurjak</i>	77
9. Three-dimensional hysterosonosalingography <i>S. Kupesic, A. Kurjak and D. Bjelos</i>	85
10. Three-dimensional imaging of intrauterine devices <i>R. Bauman, S. Kupesic and A. Kurjak</i>	97
11. Three-dimensional ultrasound in urogynecology <i>I. Bekavac, S. Kupesic and A. Kurjak</i>	103
12. Three-dimensional sonoembryology of the first trimester <i>A. Kurjak, T. Zodan and S. Kupesic</i>	109
13. The assessment of normal fetal anatomy <i>B. Benoit, M. Kos and A. Kurjak</i>	121
14. The normal and abnormal fetal face <i>B. Benoit, M. Kos and A. Kurjak</i>	127

15. The assessment of abnormal fetal anatomy <i>A. Kurjak, M. Kos, B. Benoit and S. Kupesic</i>	133
16. Three-dimensional ultrasound markers of chromosomal anomalies <i>A. Kurjak and R. Matijevic</i>	143
17. Three-dimensional ultrasound for nuchal translucency measurement at 10–14 weeks of gestation <i>B. L. Chung, Y. P. Kim and M. H. Nam</i>	151
18. Three-dimensional color and power imaging: experience in prenatal diagnosis <i>R. Matijevic and A. Kurjak</i>	155
19. Three-dimensional fetal echocardiography <i>G. Bega and K. Kuhlman</i>	161
20. Three-dimensional power Doppler in the study of placental and umbilical cord abnormalities <i>A. D. Hull and D. H. Pretorius</i>	167
21. Fetal brain assessment by three-dimensional ultrasound <i>R. K. Pooh</i>	171
22. Three-dimensional neonatal neurosonography <i>G. Thieme, M. L. Manco-Johnson and D. Cioffi-Ragan</i>	181
23. Non-gynecological three-dimensional ultrasound <i>A. Kratochwil</i>	191
24. Three-dimensional sonography of the breast <i>C. F. Weismann</i>	215
25. The role of three-dimensional and power Doppler ultrasound in evaluation of breast lesions <i>I. Bekavac, E. Cosmi and S. Kupesic</i>	229
26. Three-dimensional ultrasonography in hepatogastroenterology <i>G. Esmat</i>	235
27. Advantages, limitations and future developments of three-dimensional ultrasound in gynecology and obstetrics <i>A. Kurjak and S. Kupesic</i>	243
28. Telemedicine performed by three-dimensional ultrasound <i>K. Kettl</i>	253
Index	257